

讨论病例



2016 中国广州

- 女性，45岁
- 现病史：自觉腰部疼痛两年余，无下肢放射痛。外院MR提示第一腰椎肿瘤占位
- 既往史、个人史、月经婚育史、家族史无特殊
- 专科体查：腰背部敲击疼痛，双下肢肌力、感觉正常
- 实验室检查无明显特殊

矢状位

T2WI



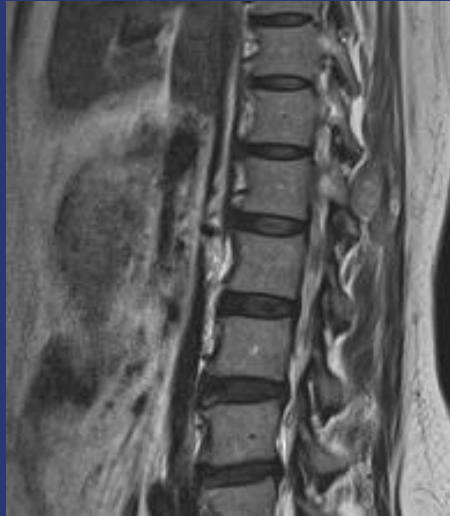

T1WI



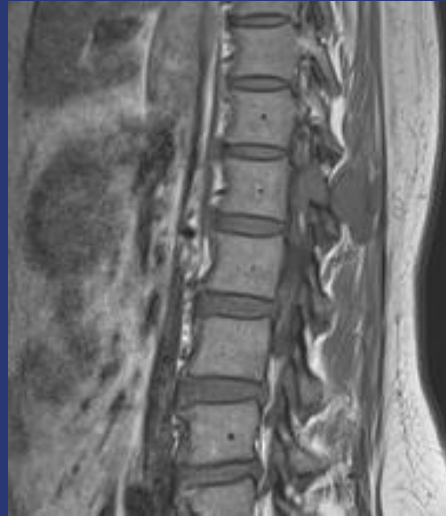

T1WI+C



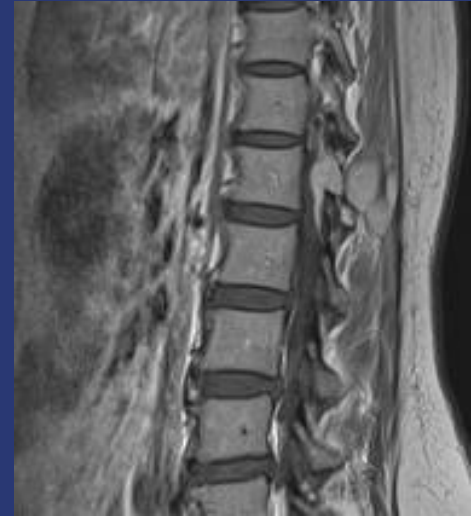

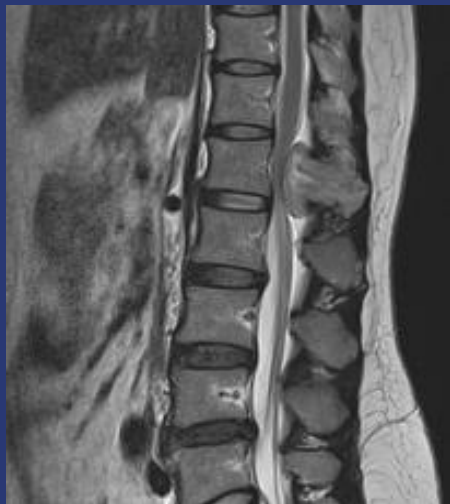

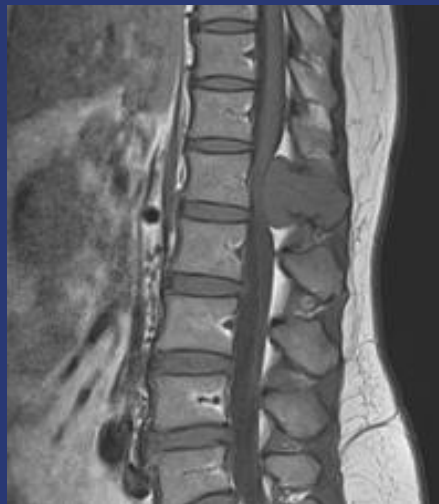

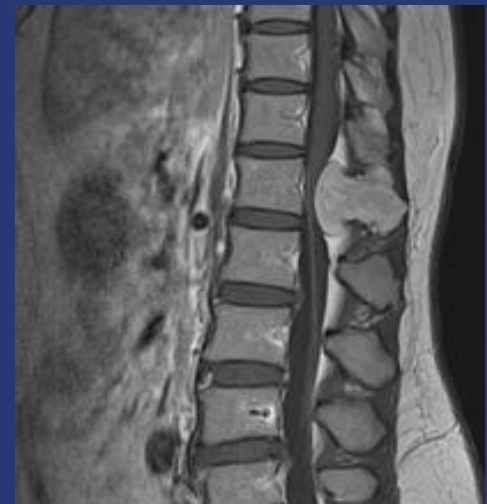

横断位



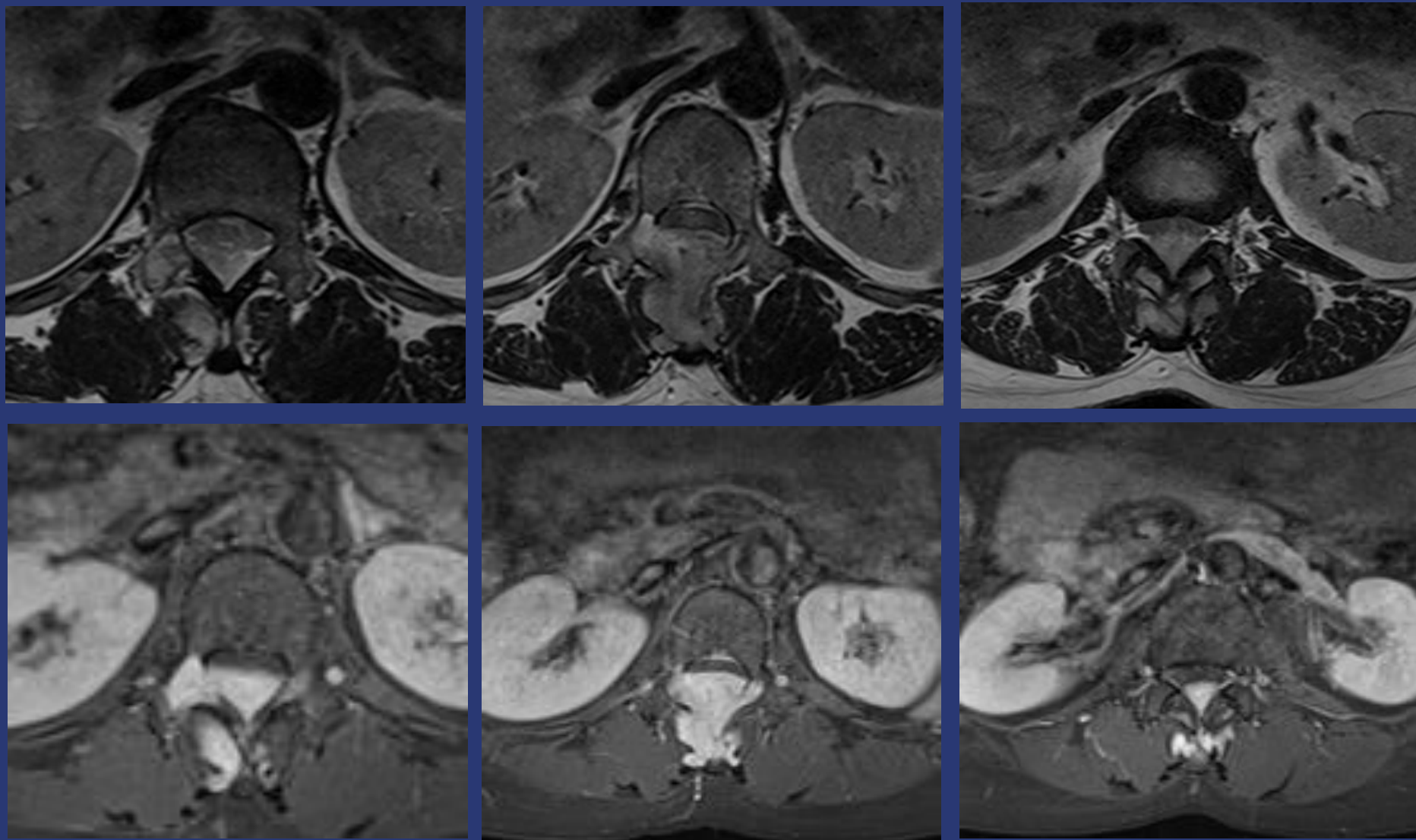

冠状位压脂增强





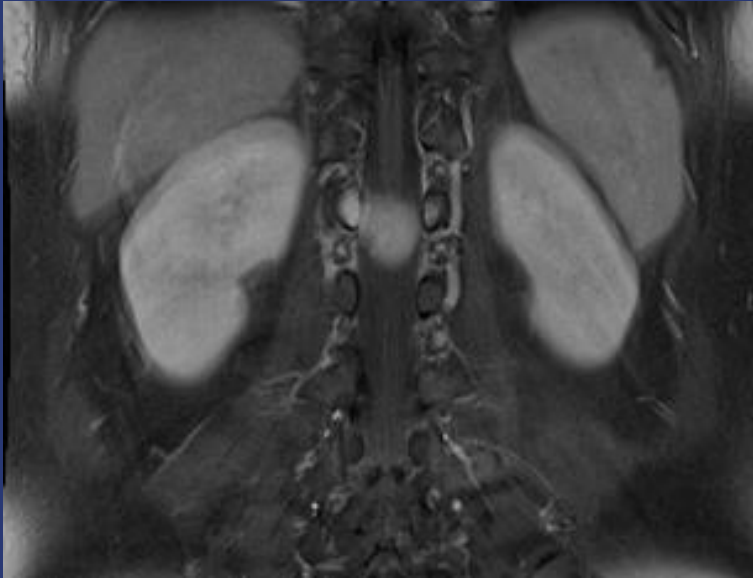

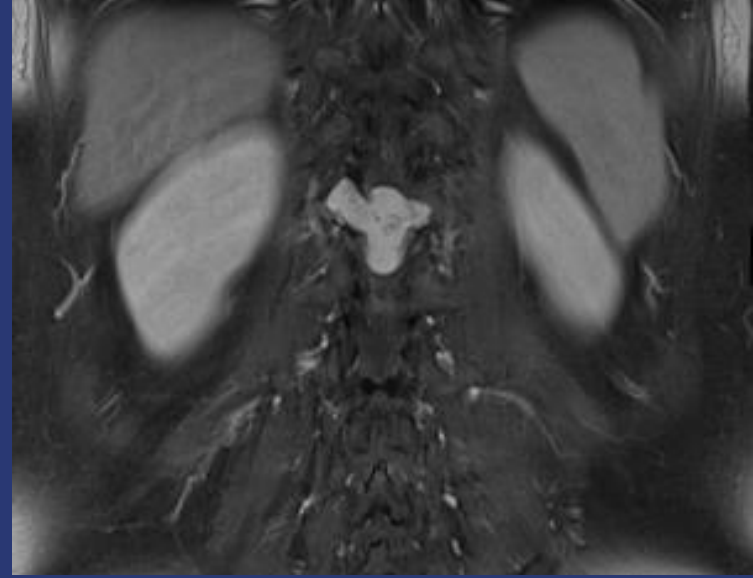

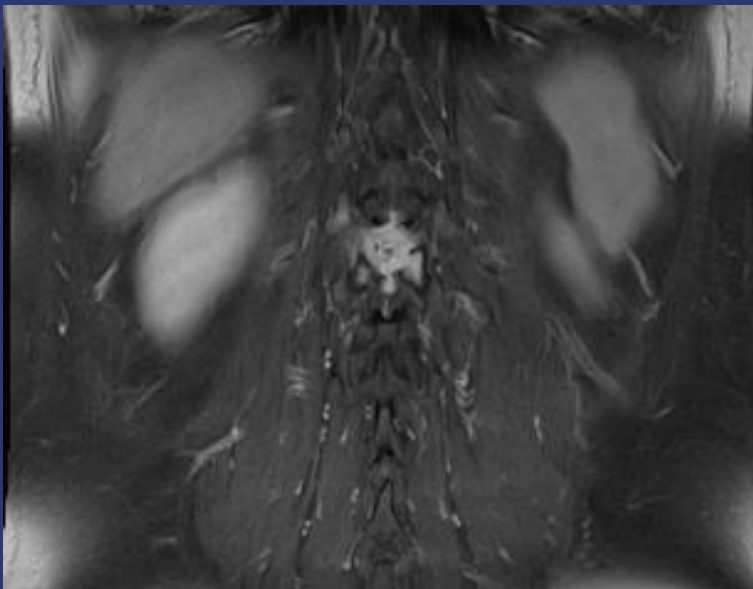

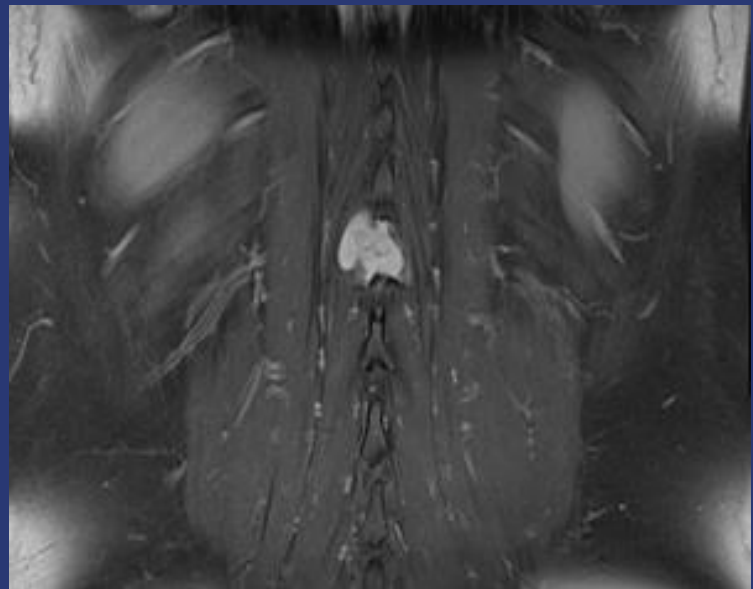

MÖNK

Monk © Cream visual LITTLE DOG

www.monkhome.com

86Free.Com