

病例讨论



2016 中国广州

临床资料

- 男，29岁，
- 反复头痛，烦躁、意识障碍1月半
- 病前2月曾有发烧、感冒病史
- 查体：意识模糊，双眼球向左侧凝视，四肢肌张力正常，双侧肱二头肌腱反射、膝腱反射（++），双侧Babinski征（-），颈强，颈胸4横指

辅助检查

- 血常规：Hb 119g/L，RNC 4.15T/L
- 肝功能：AST55U/L
- 肾功能：正常
- 脑脊液常规：总蛋白0.9g/L，GLU 91.8mmol/L，Cl 107.2mmol/L，白蛋白32.2g/L
- 脑脊液见少许淋巴细胞

T2WI



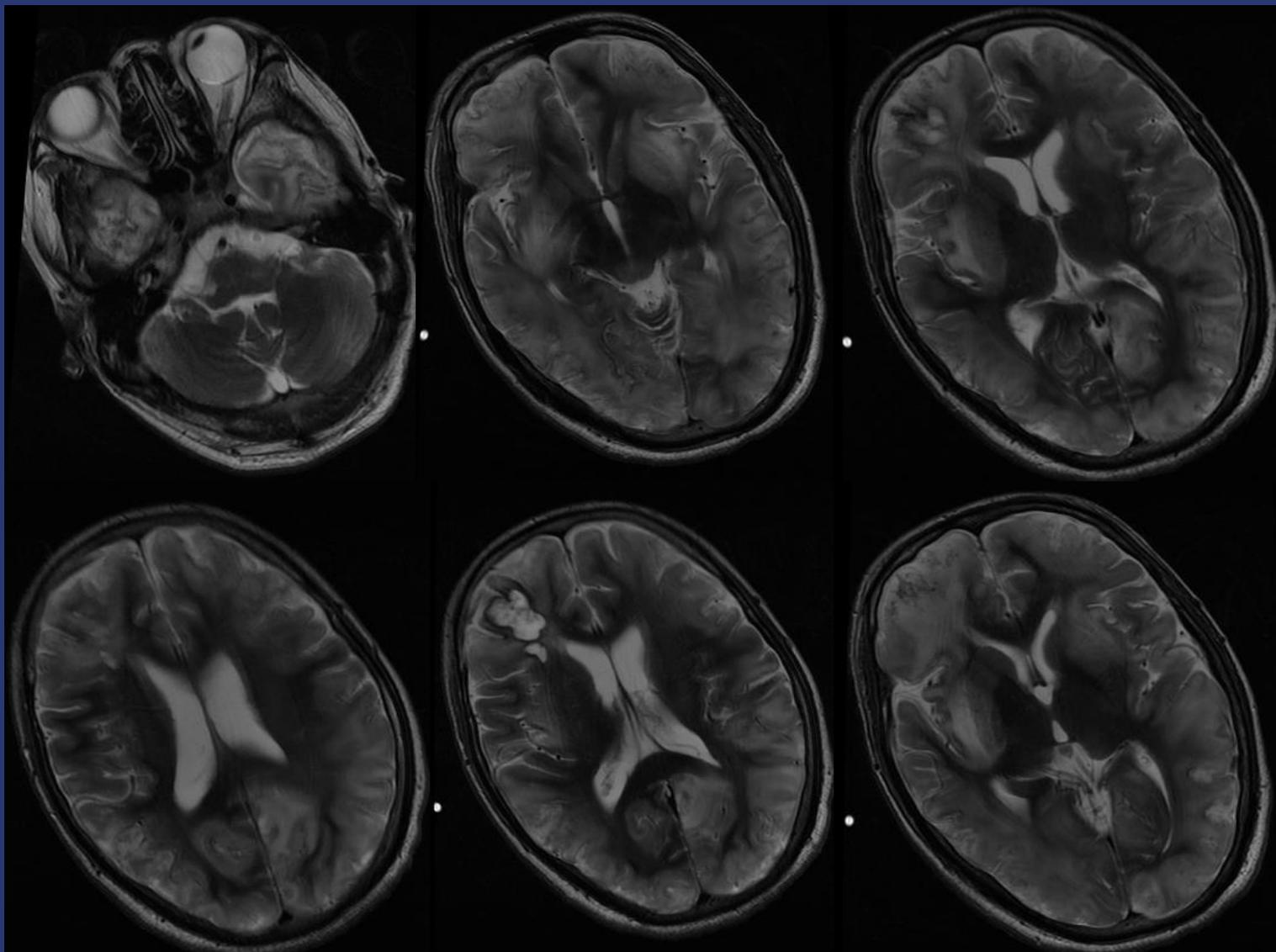

T1WI



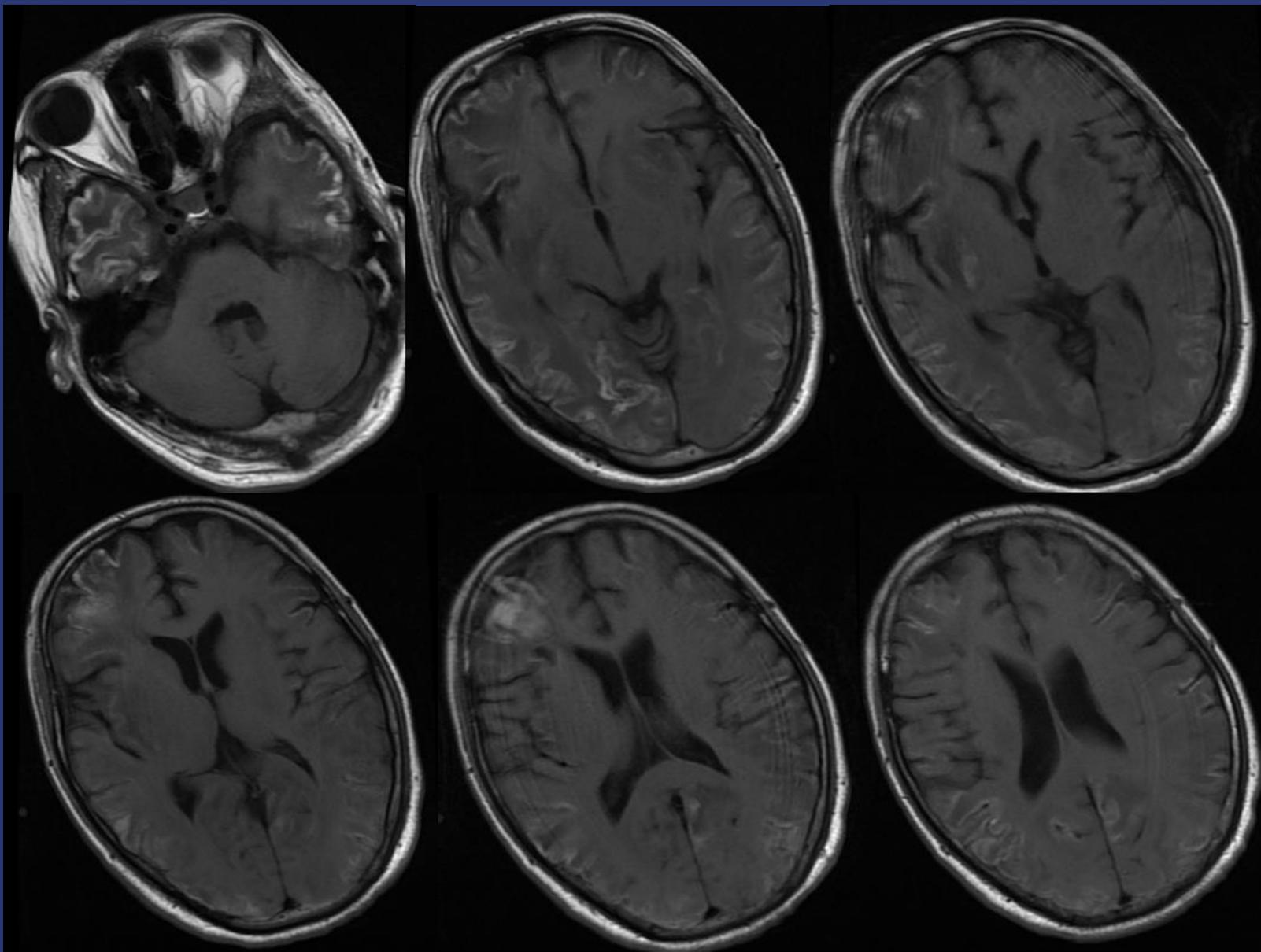

FLAIR



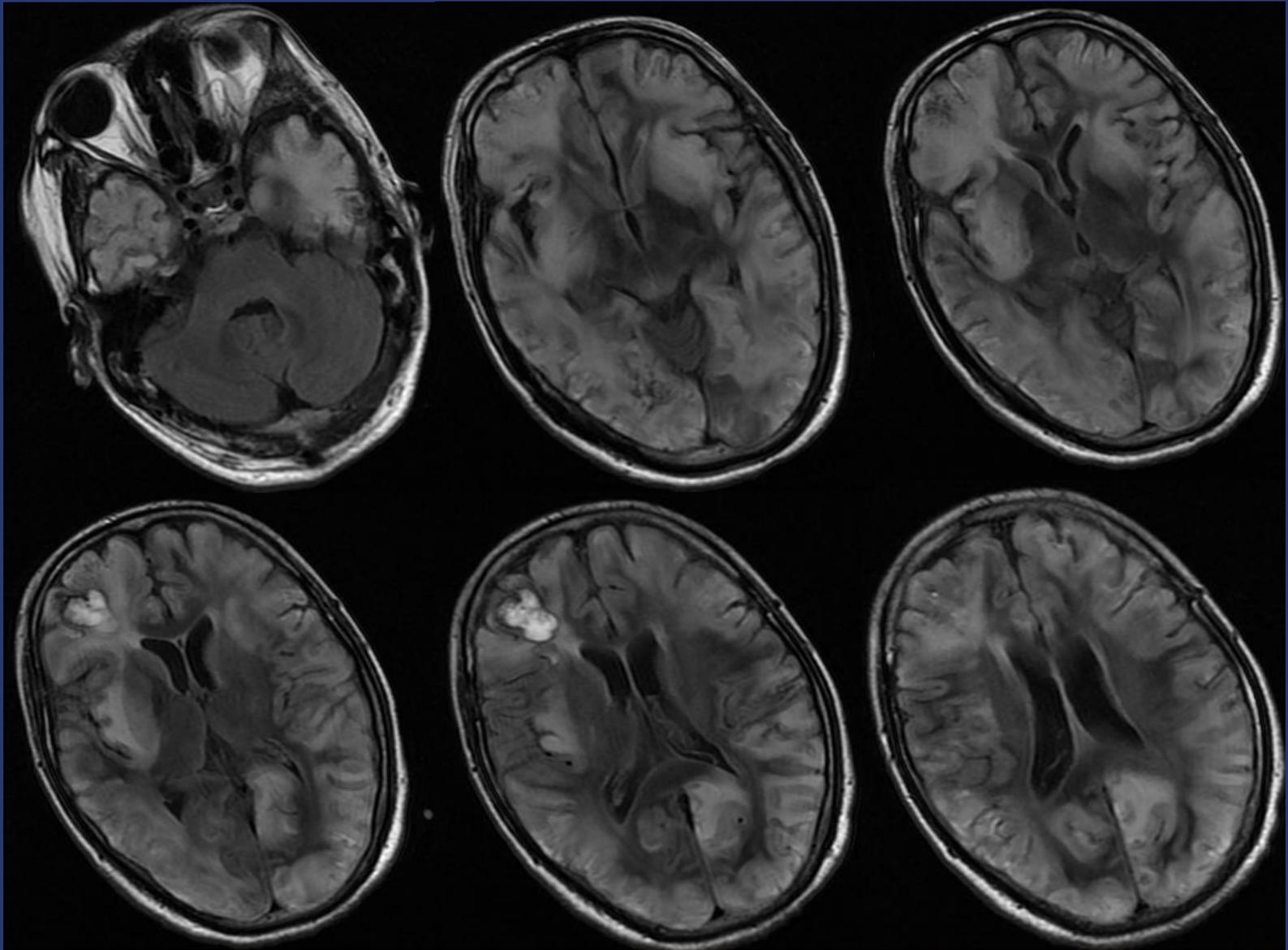

DWI



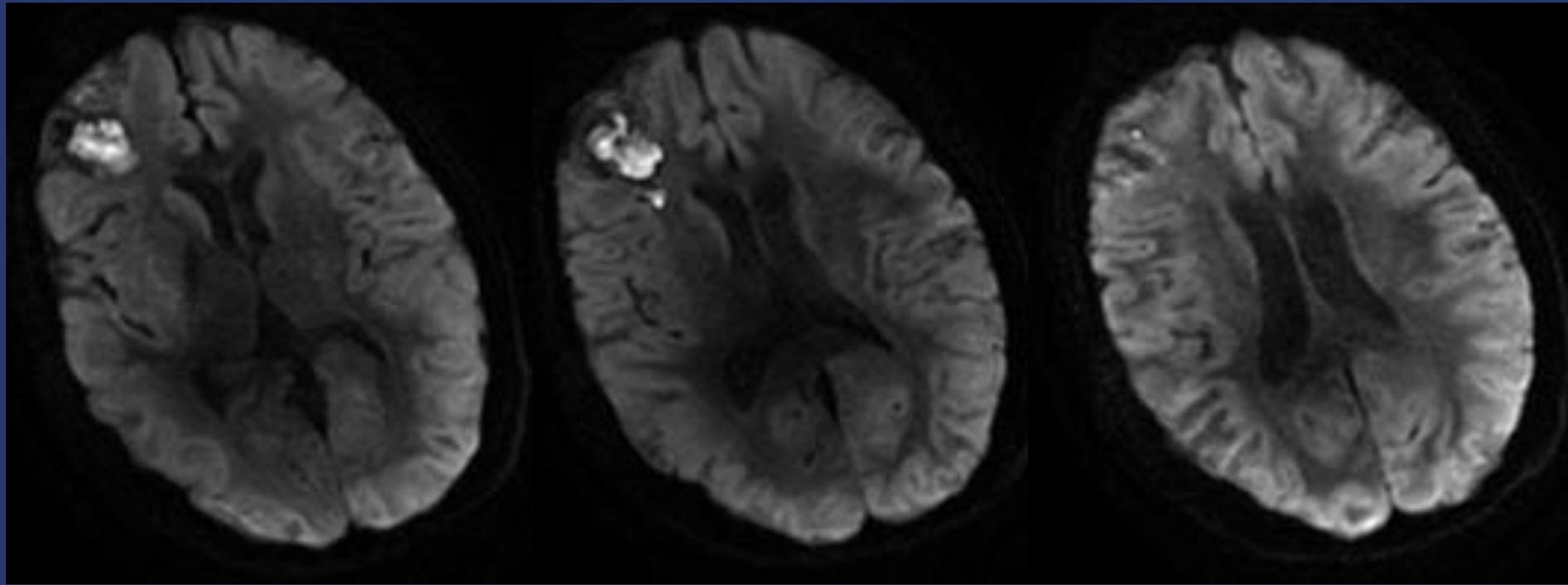

CE T1WI



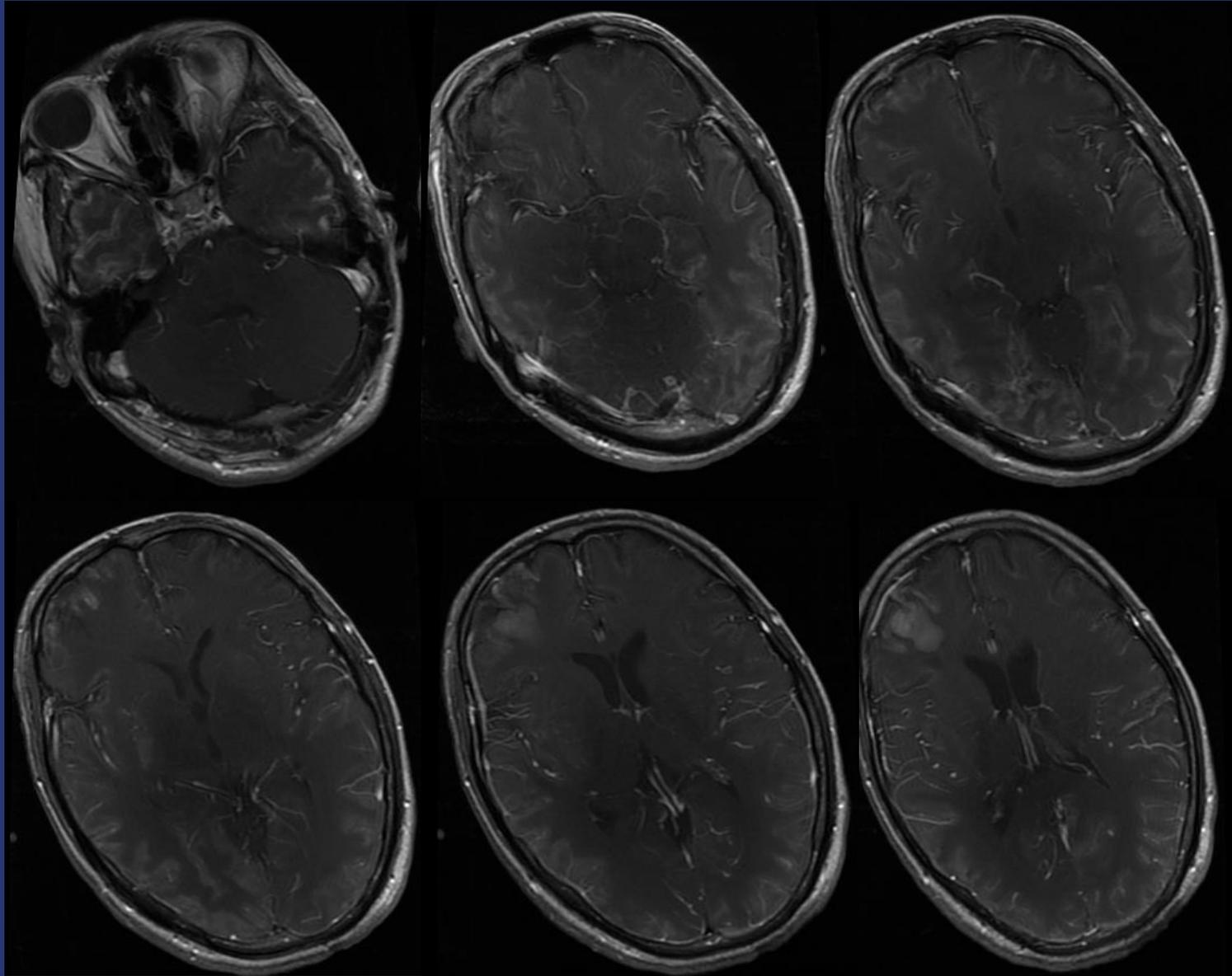

CE T1WI



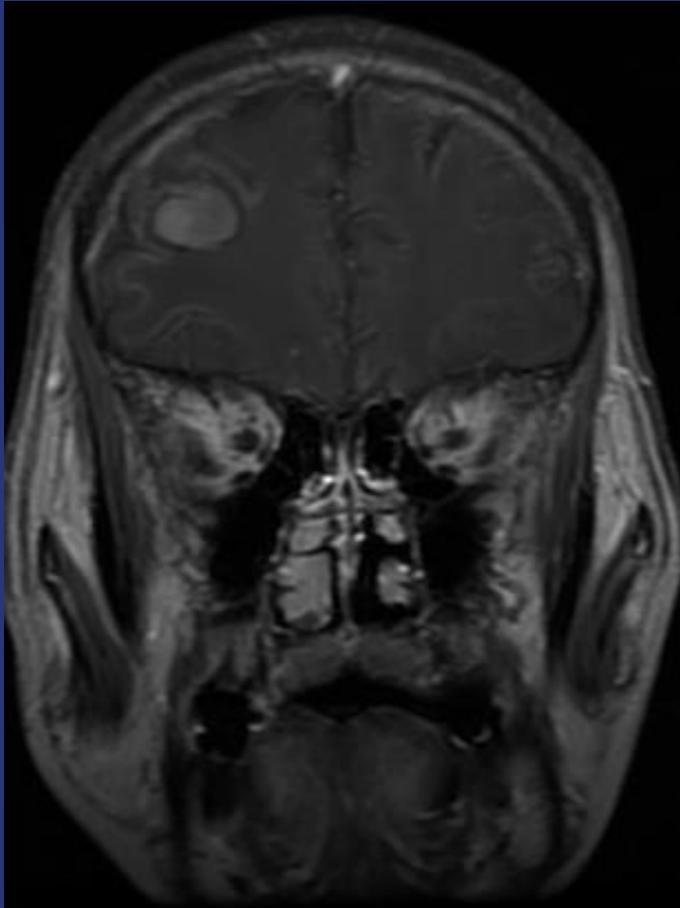

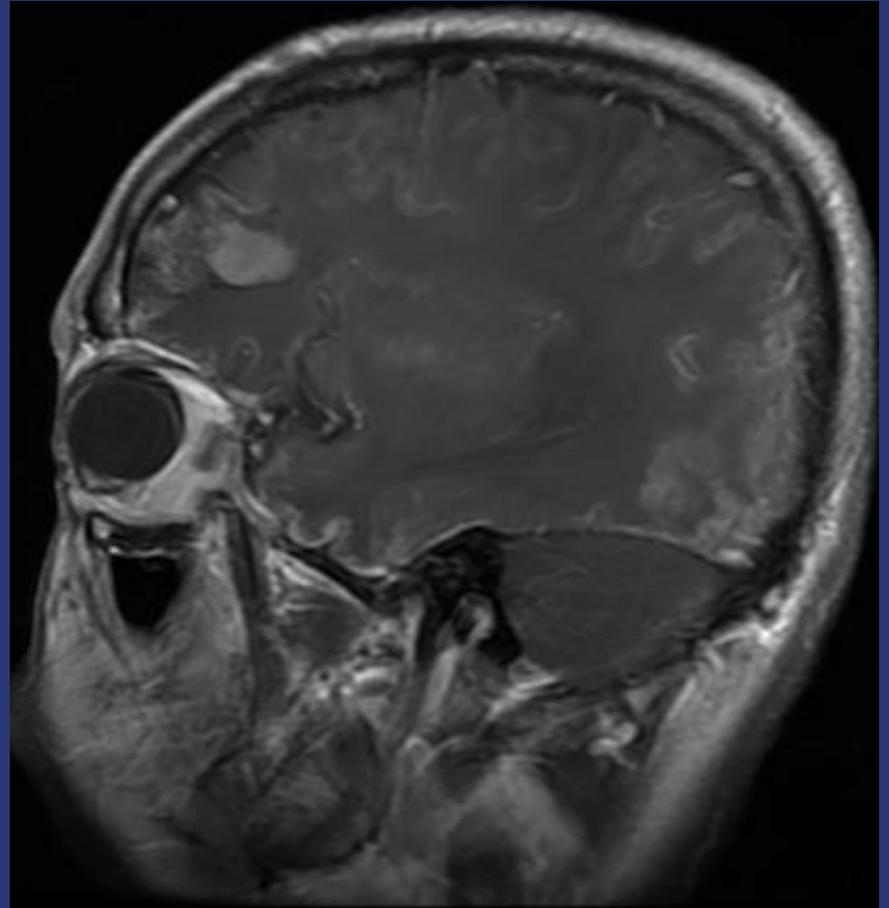

PET-CT

