

病例讨论



2016 中国广州

病例

女性，52岁

体检发现肝占位2月

患者2月前外院体检发现肝占位病变，无恶心呕吐，无腹痛腹胀，无水肿，食欲、睡眠、精神好，大小便正常，体重无明显减轻

专科检查：腹平，未见腹壁静脉曲张，腹软，无压痛，无反跳痛，肝脾肋下未触及，Murphy征阴性，输尿管无压痛。移动性浊音阴性，肝脏叩痛可疑

实验室检查：

- 乙型肝炎表面抗原（-）
- 白细胞计数： $8 \times 10^9 /L$ （3.5-9.5）
- 中性粒细胞计数： $5 \times 10^9 /L$ （1.8-6.3）
- CA19-9、AFP、CEA：（-）



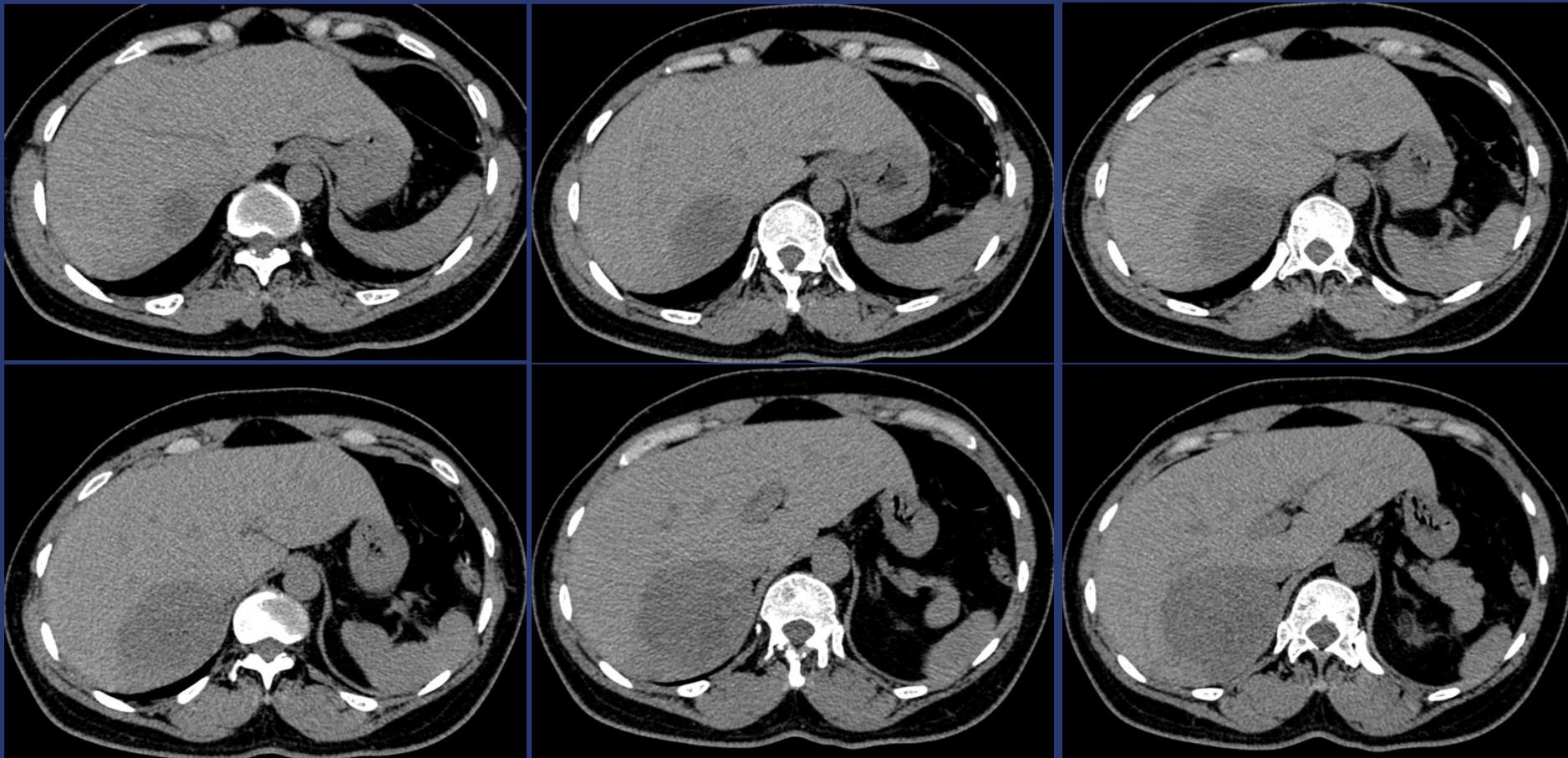

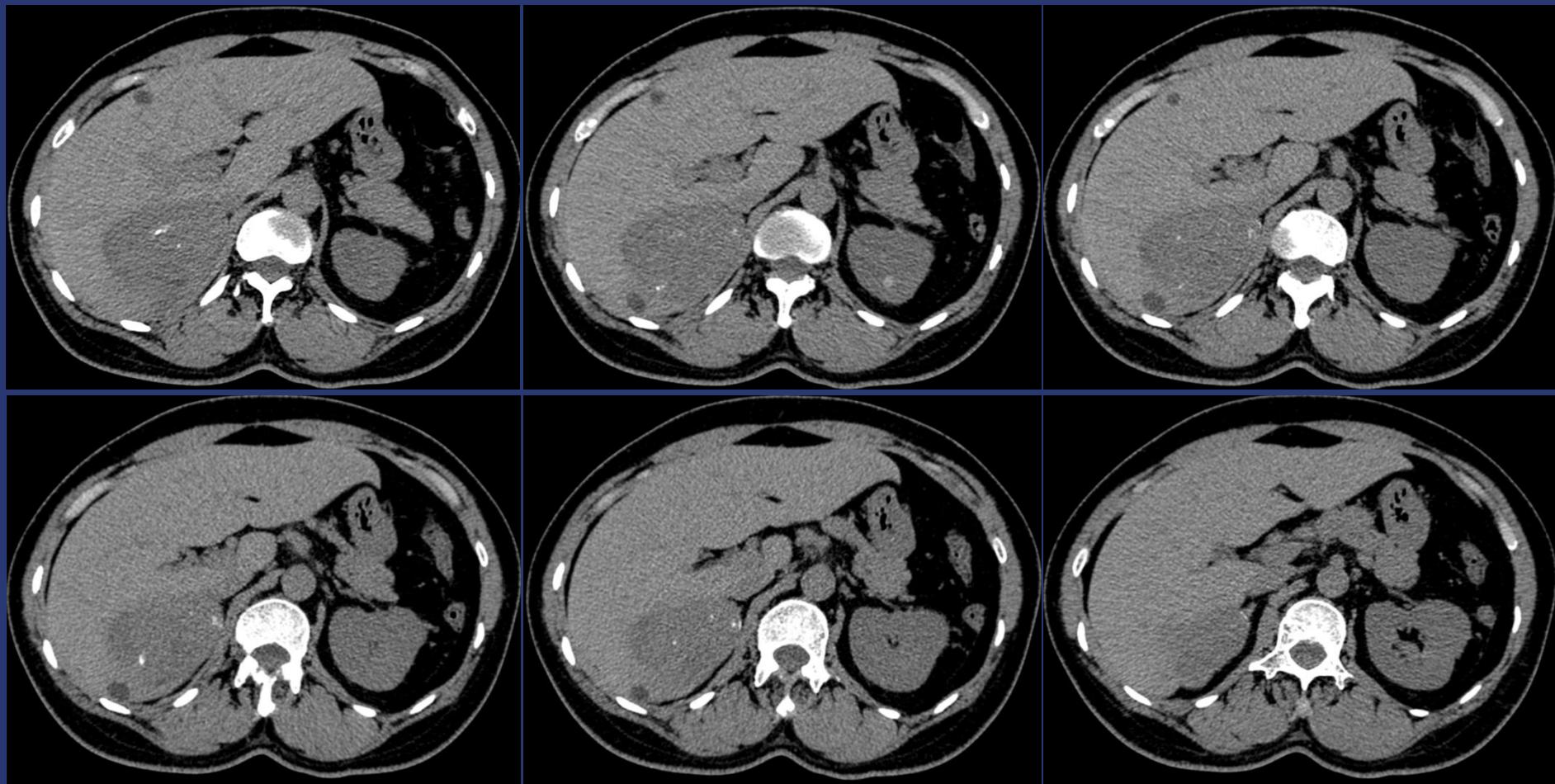

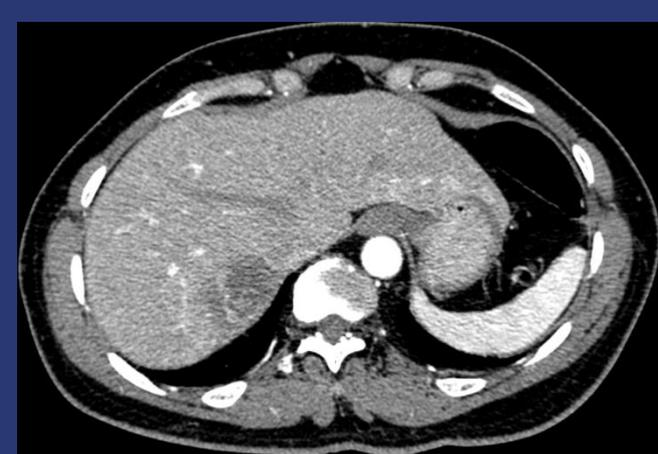

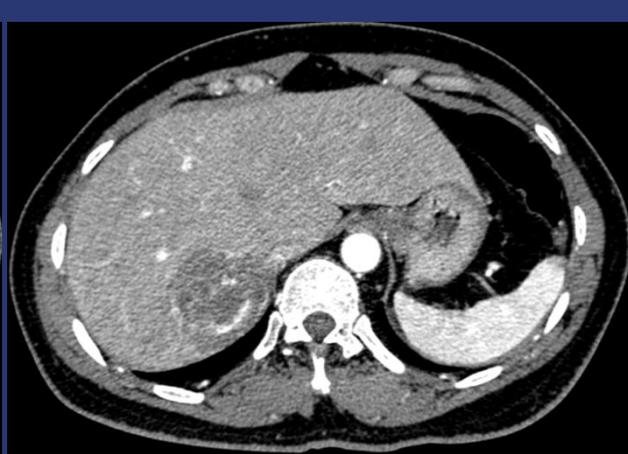

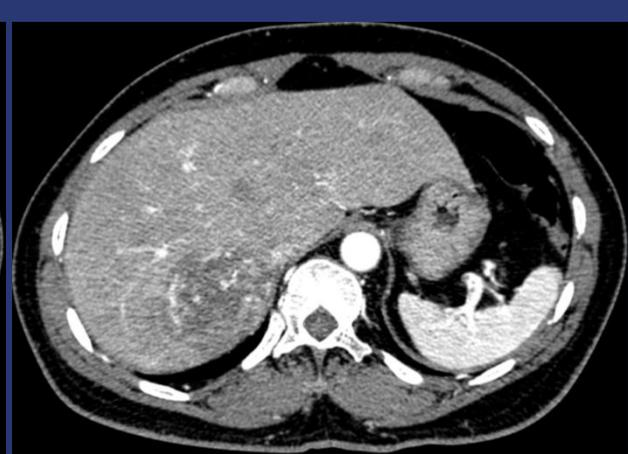

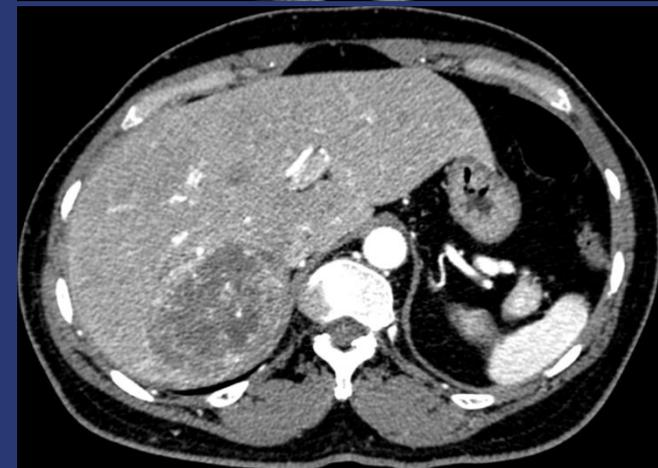

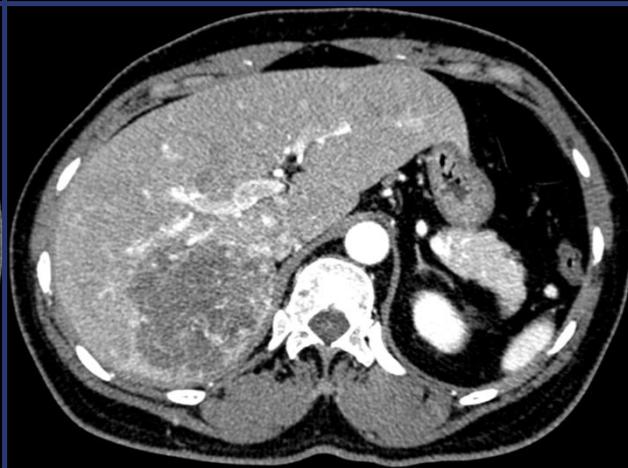

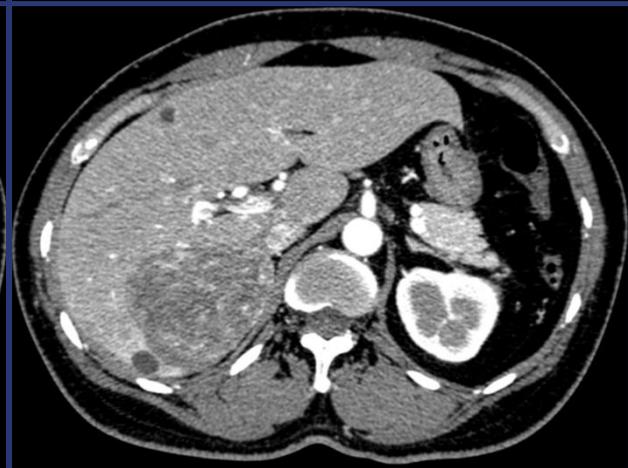

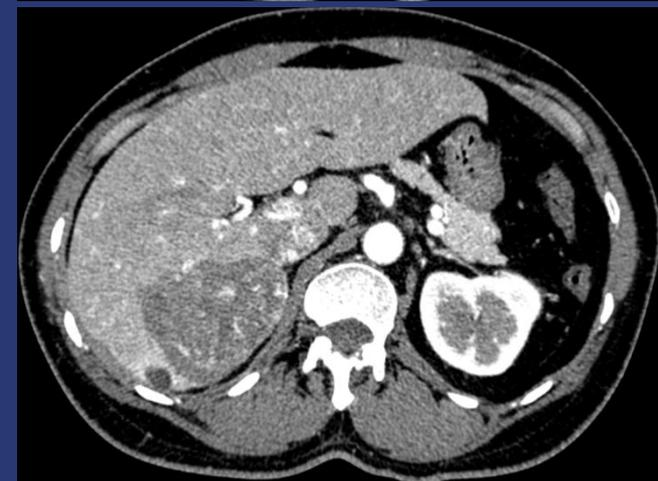

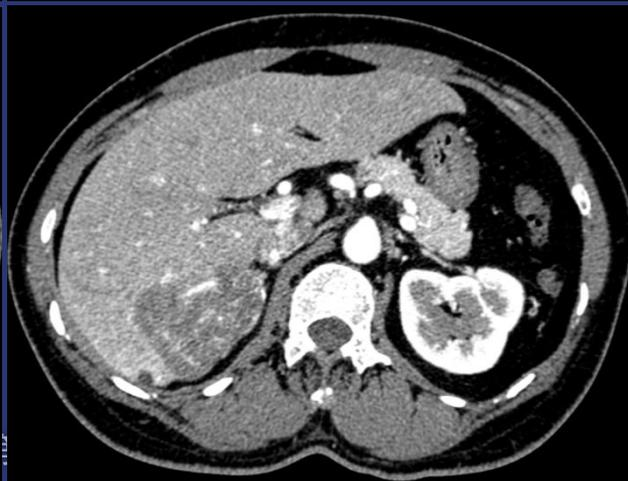

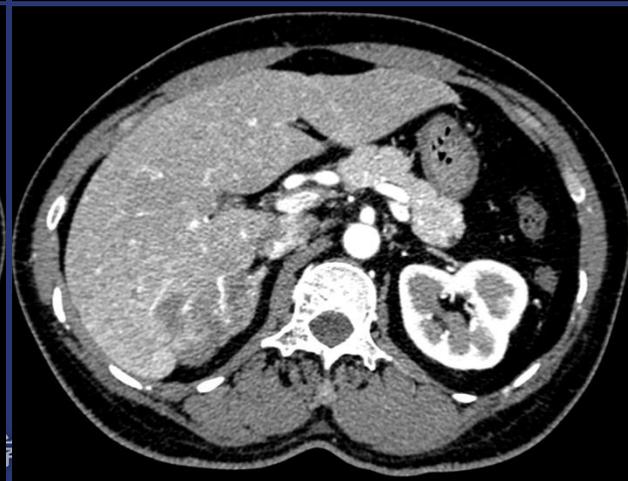

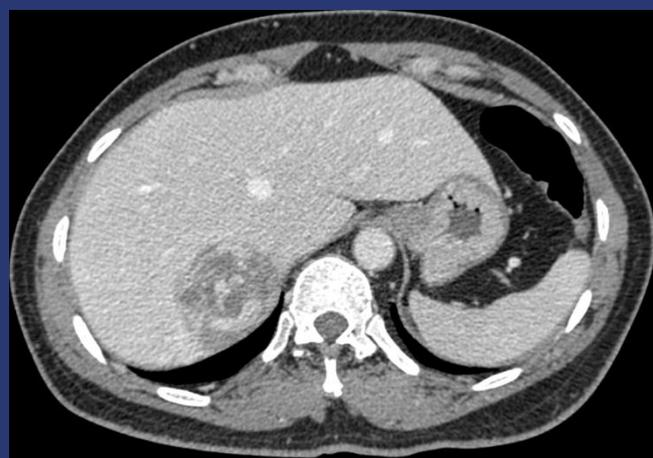

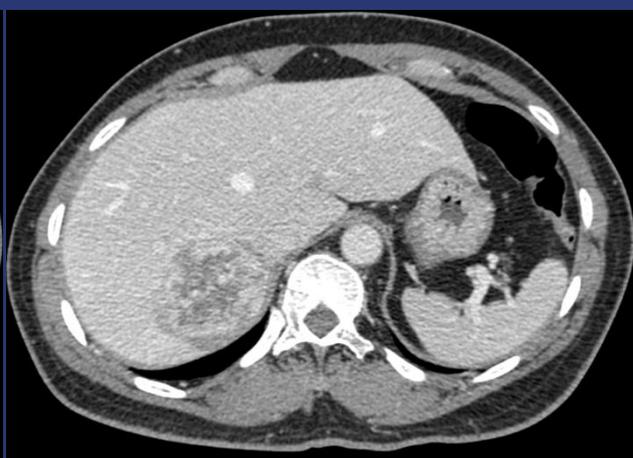

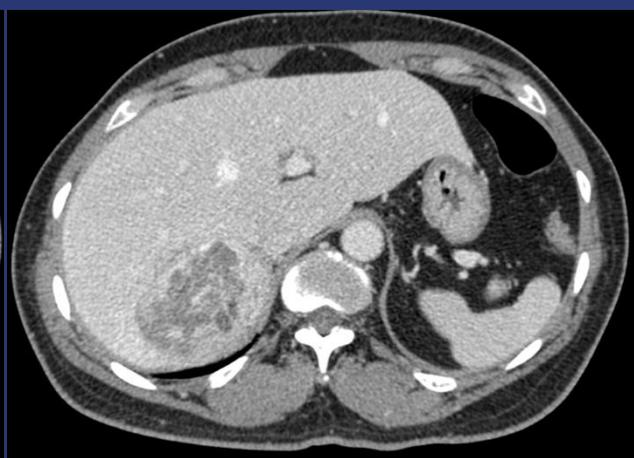

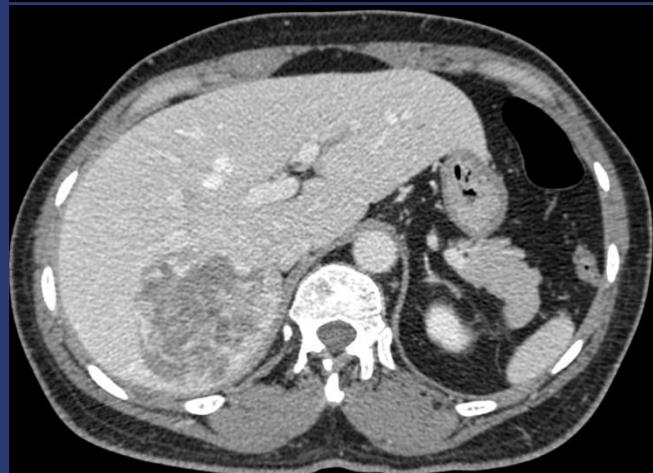

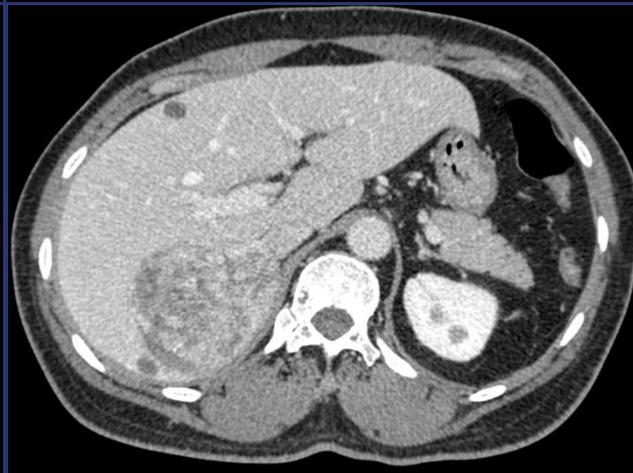

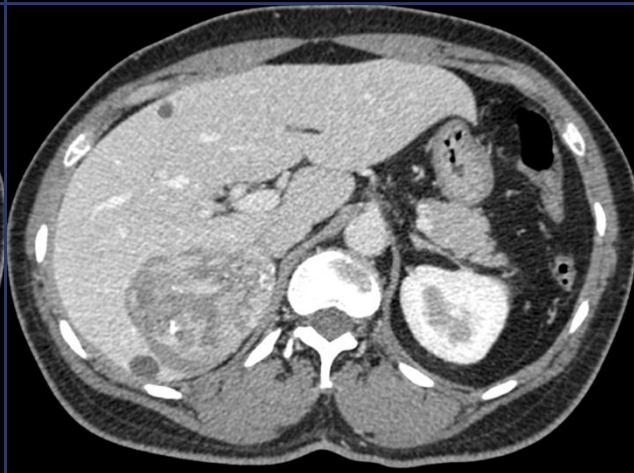

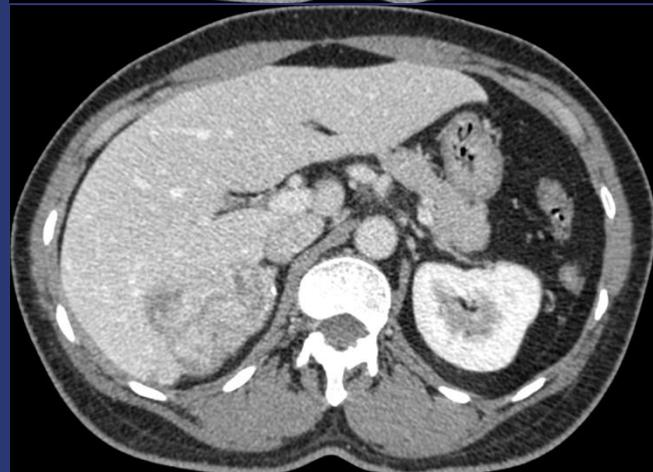

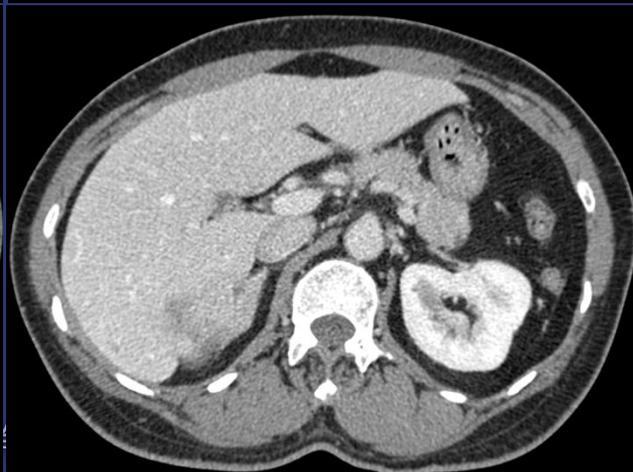

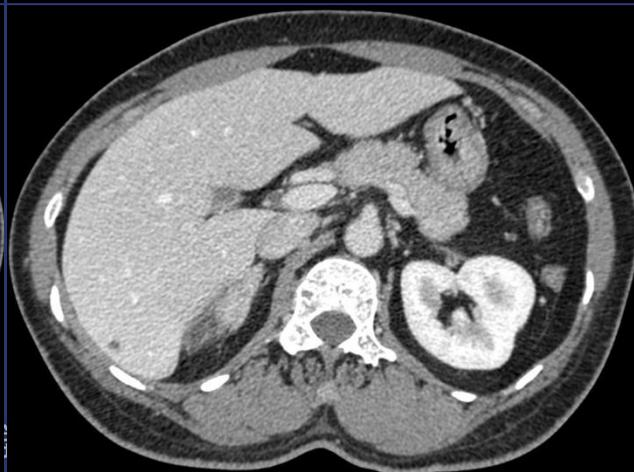

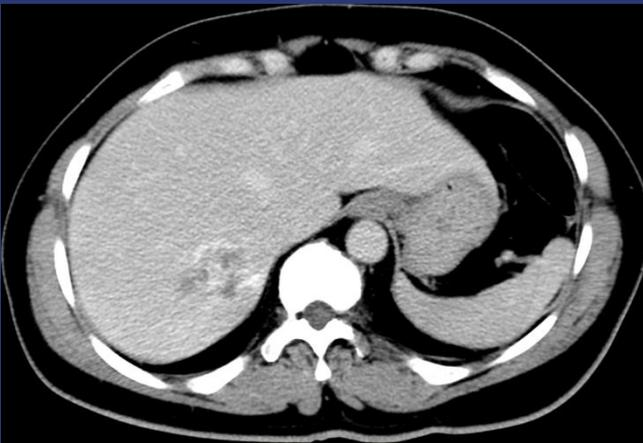

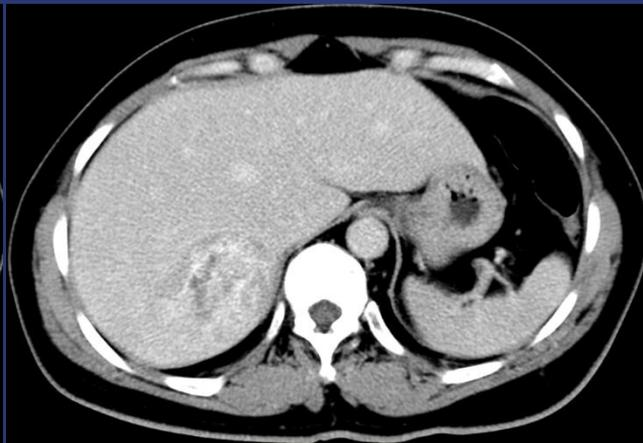

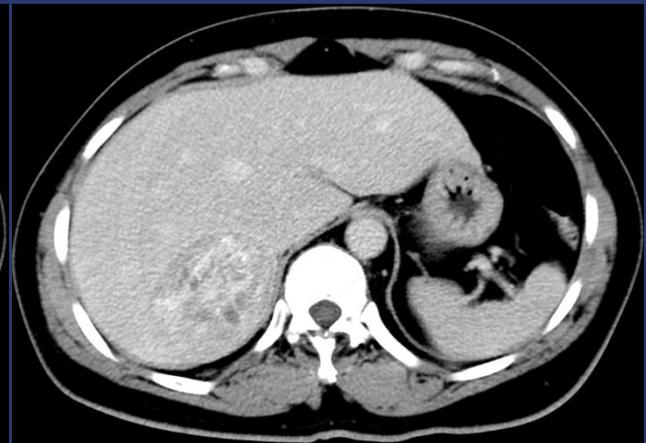

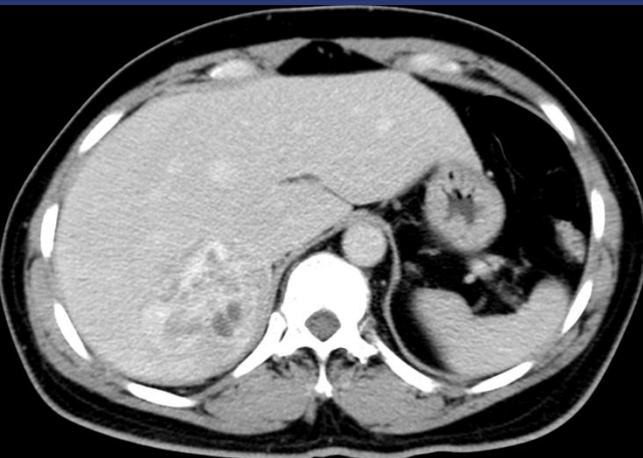

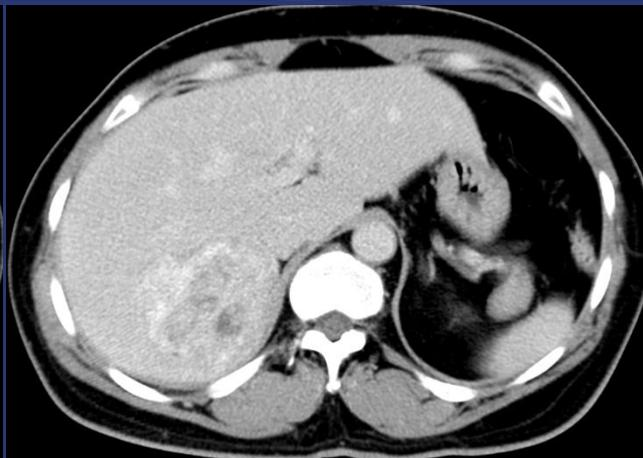

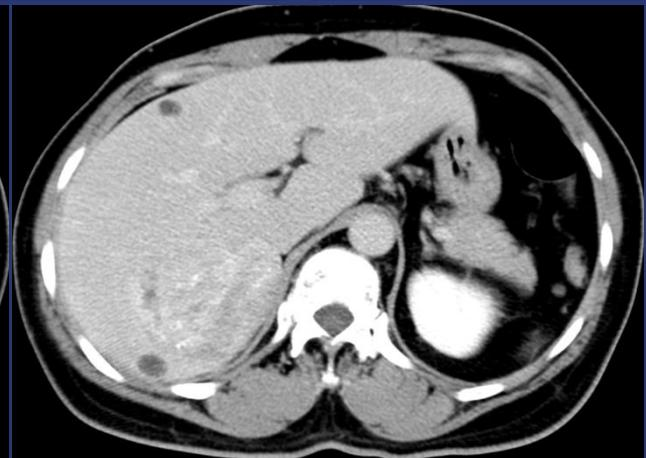

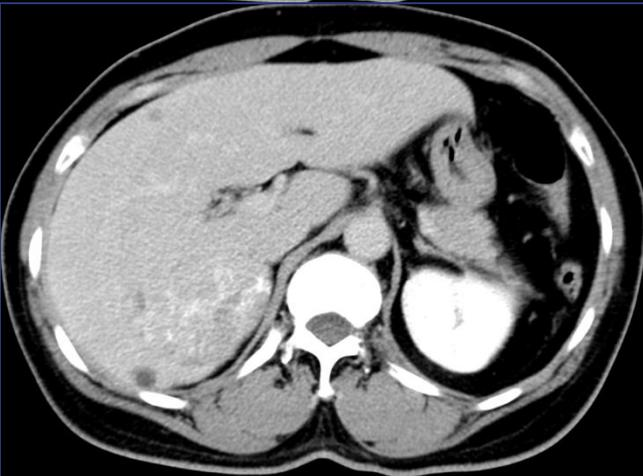

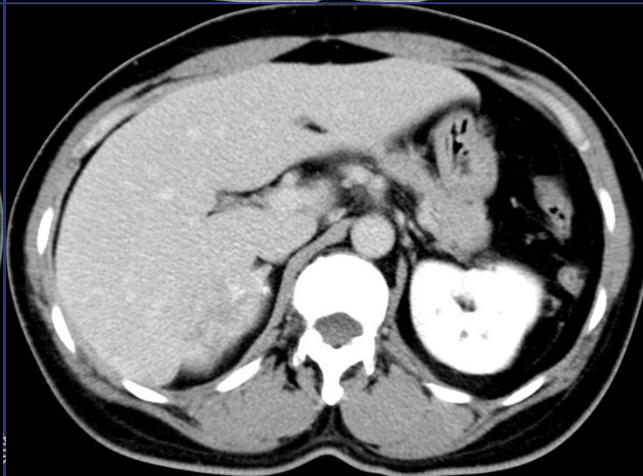

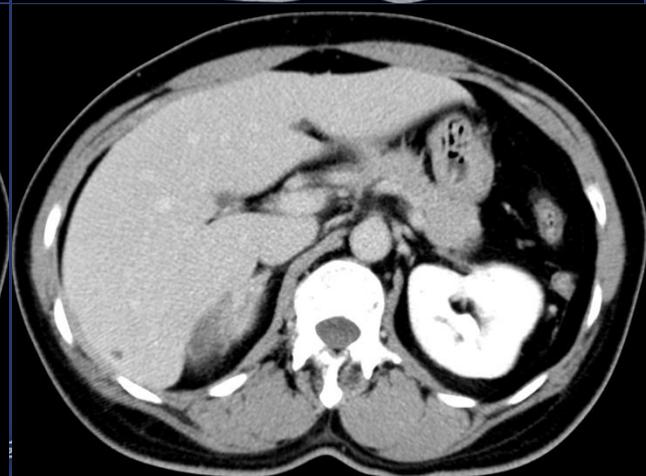

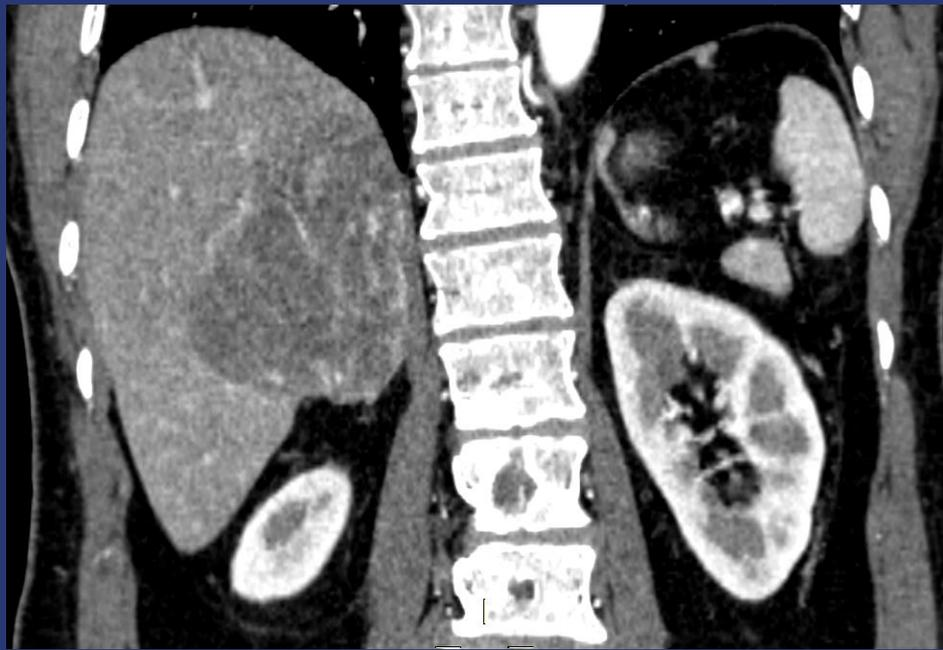

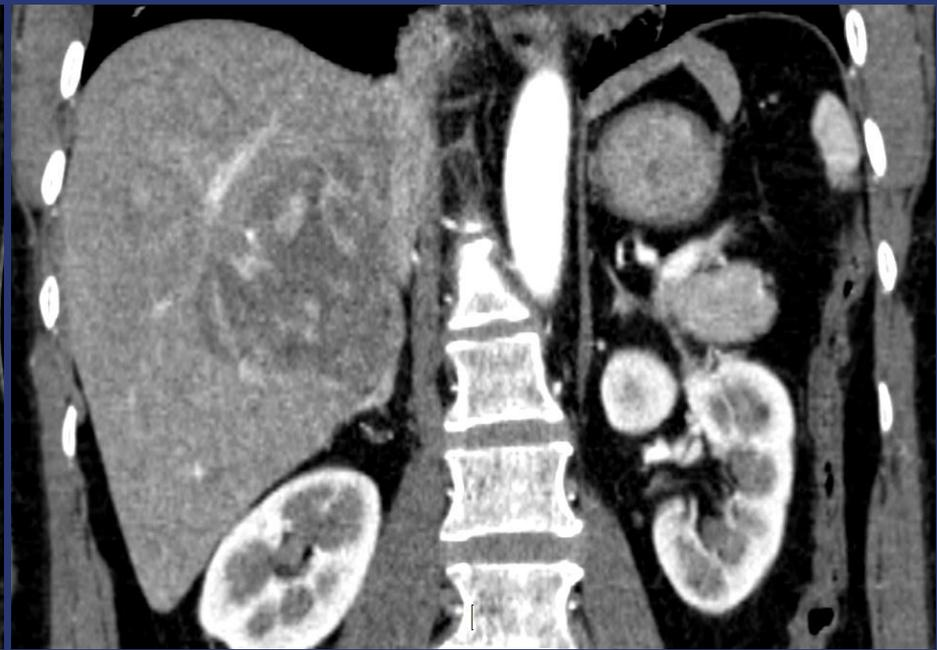

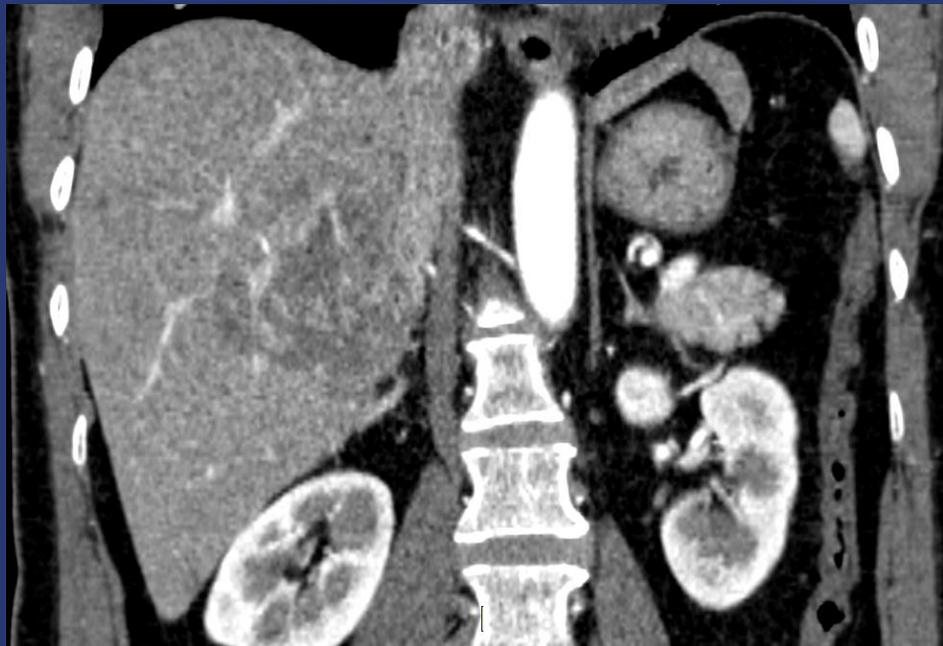

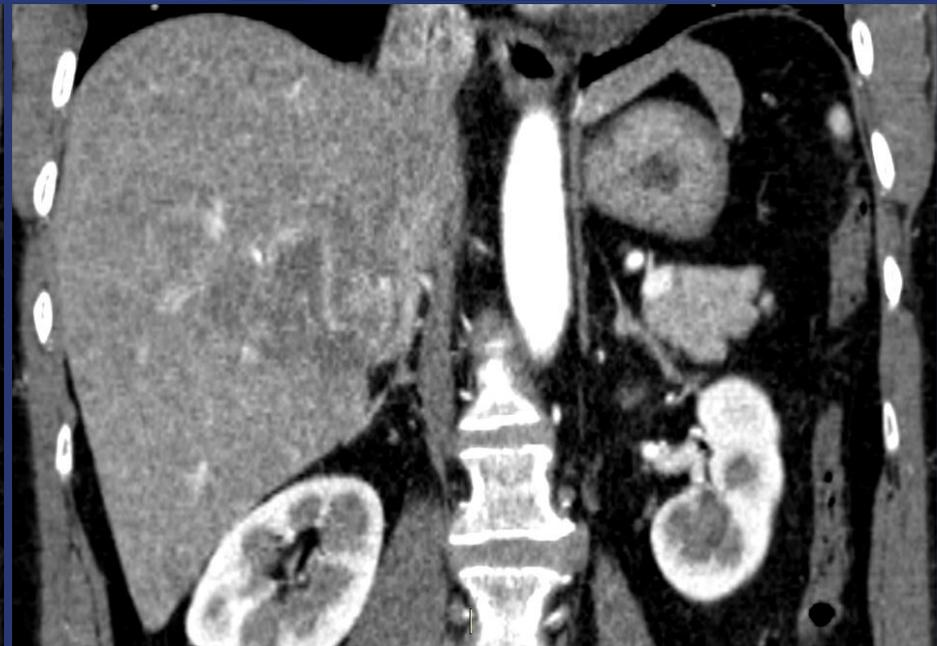

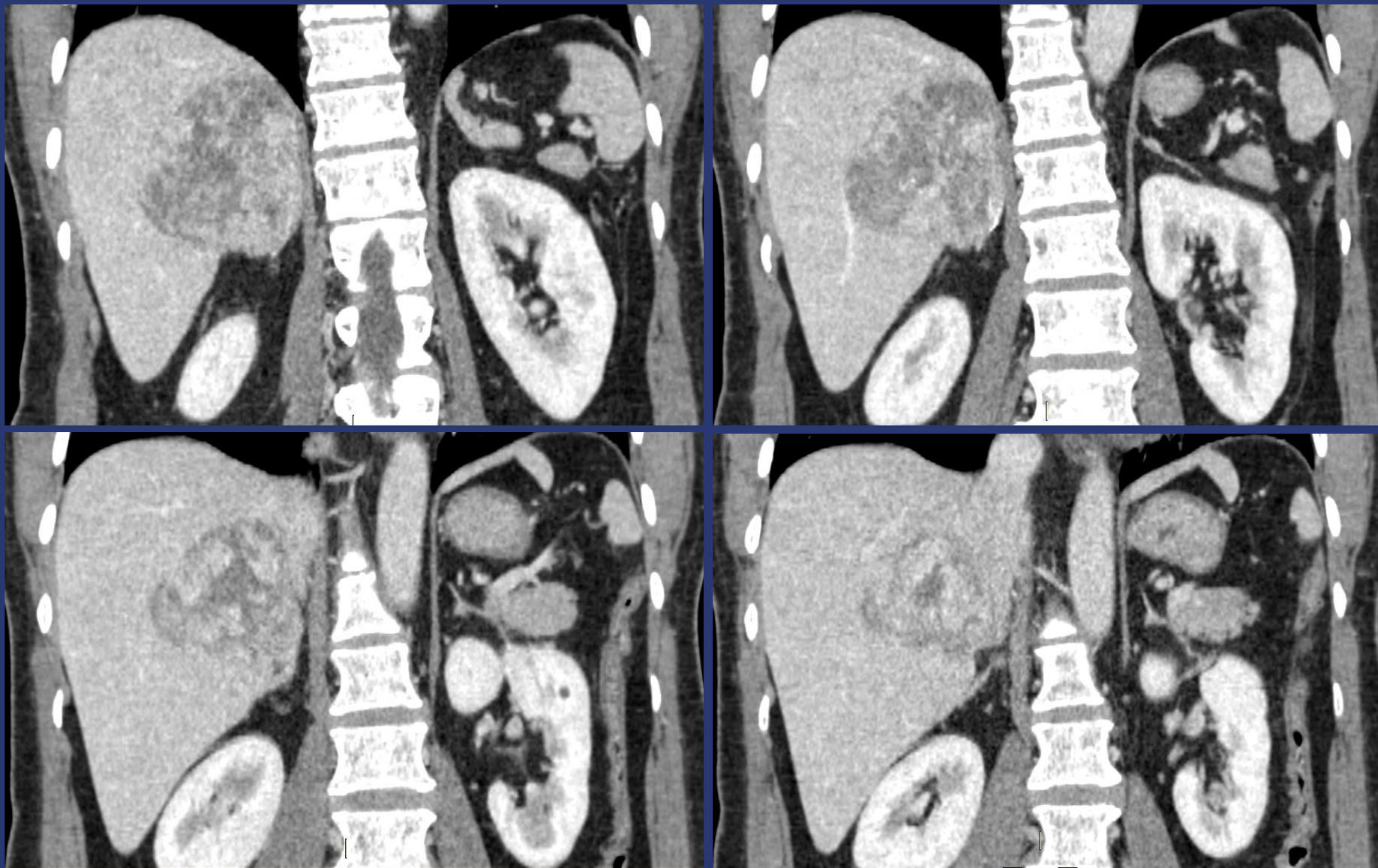

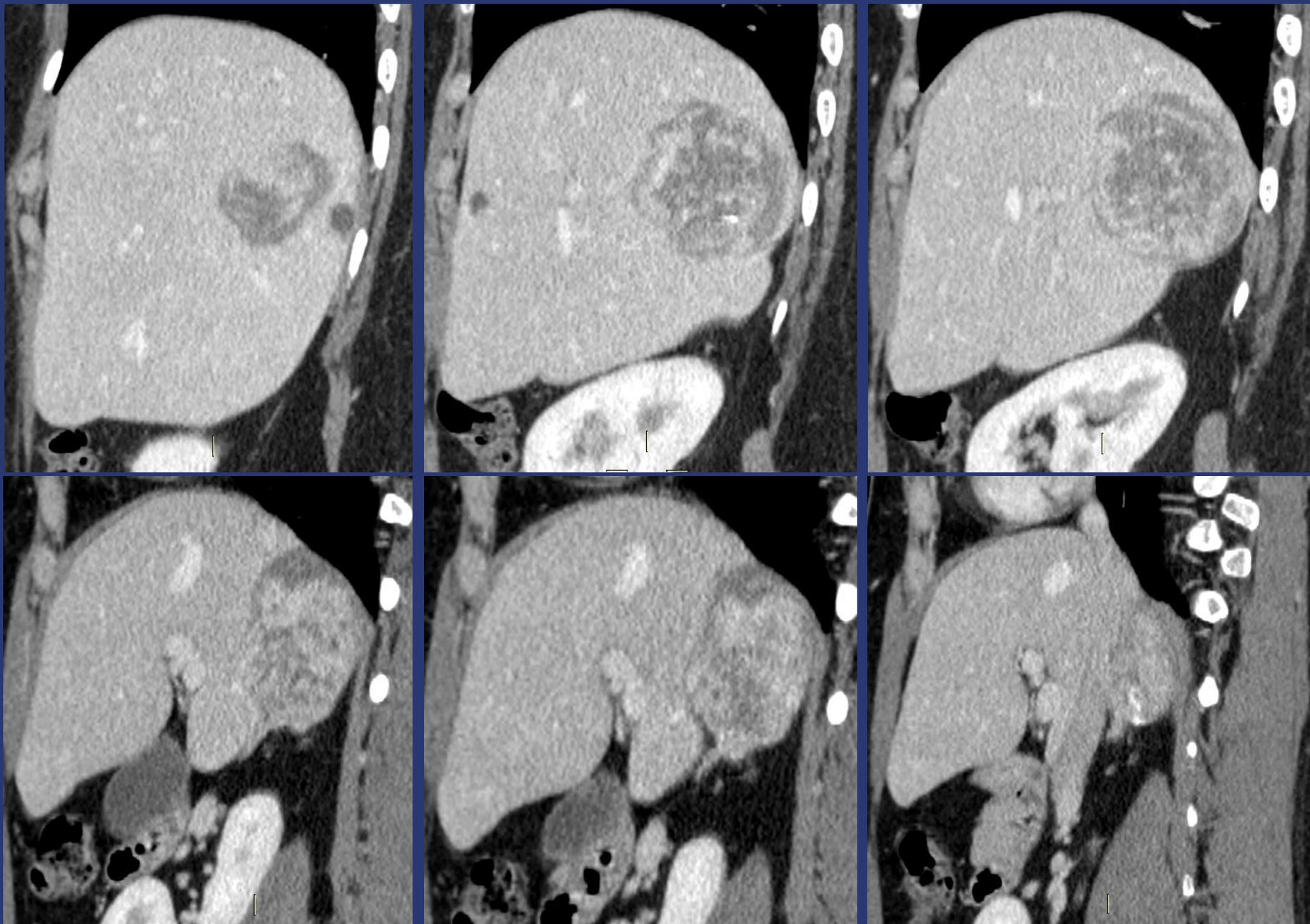

请您分析