

病例讨论



2016 中国广州

病史简介

- 男性20岁，因胸闷气促伴咳嗽1月余来诊
- 外院心脏超声检查：心包腔内肿物并大量积液，三尖瓣重度返流；PET-CT检查：心脏后下缘卵圆形肿物，FDG摄取增高，考虑恶性肿瘤可能性大
- 在外院经心包穿刺引流出暗红色液体，量不详
- 既往史、个人史和家族史无特殊

病史简介

- 听诊：心音遥远，各瓣膜区未闻及病理性杂音
- 心脏超声：心包腔肿物并少量心包积液；左心室收缩和舒张功能正常

实验室检查

- 抗链球菌溶血素O (ASO) 206Ku/L (参考值: 0-160Ku/L)
- PPD-IgG (+)
- 肌红蛋白 (MYO) 228.4ng/ml (参考值: 25-75ng/ml)
- AFP、CEA、CA125、CA15-3、CA19-9、Fer (铁蛋白)、TG (甲状腺球蛋白)、TPSA (前列腺特异抗原) 均无异常

CMR

HASTE



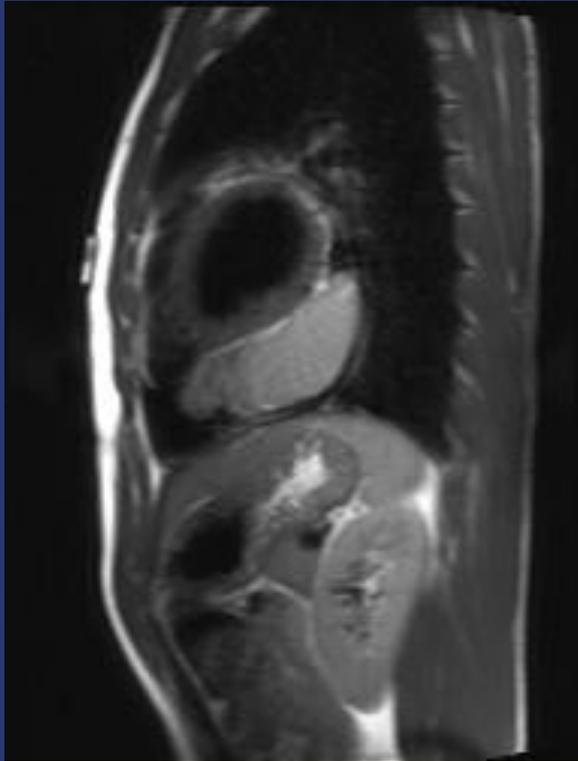

HASTE

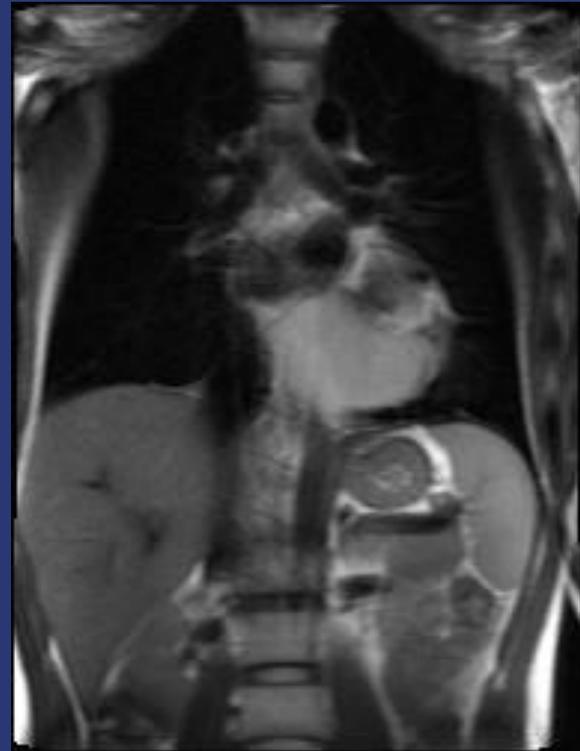

CMR

TSE-T1



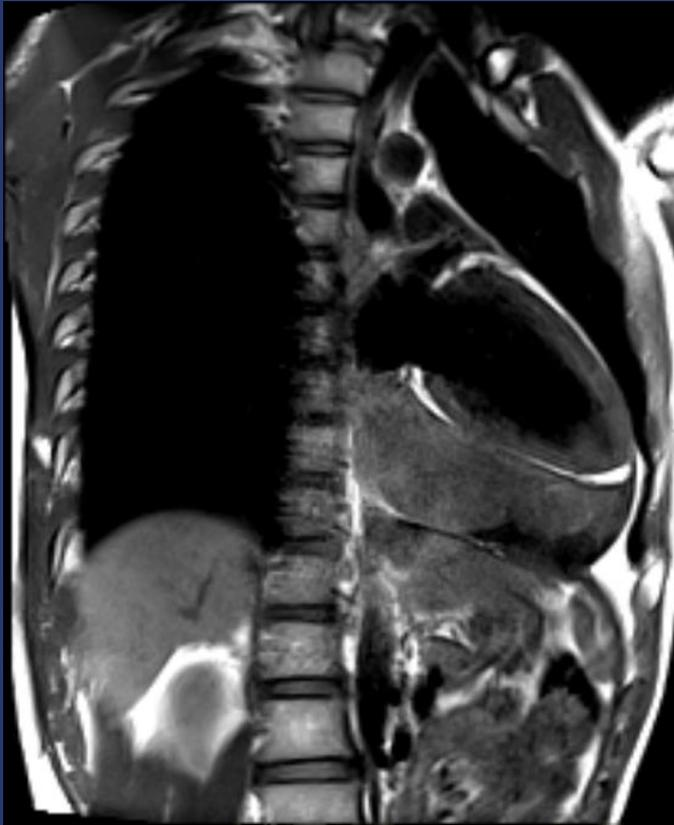

TSE-T2



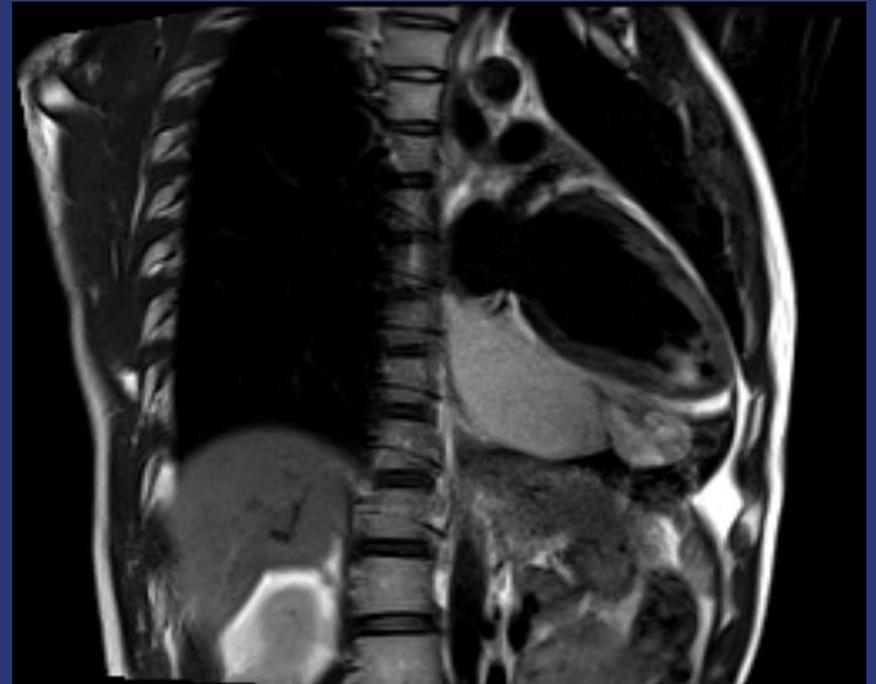

CMR



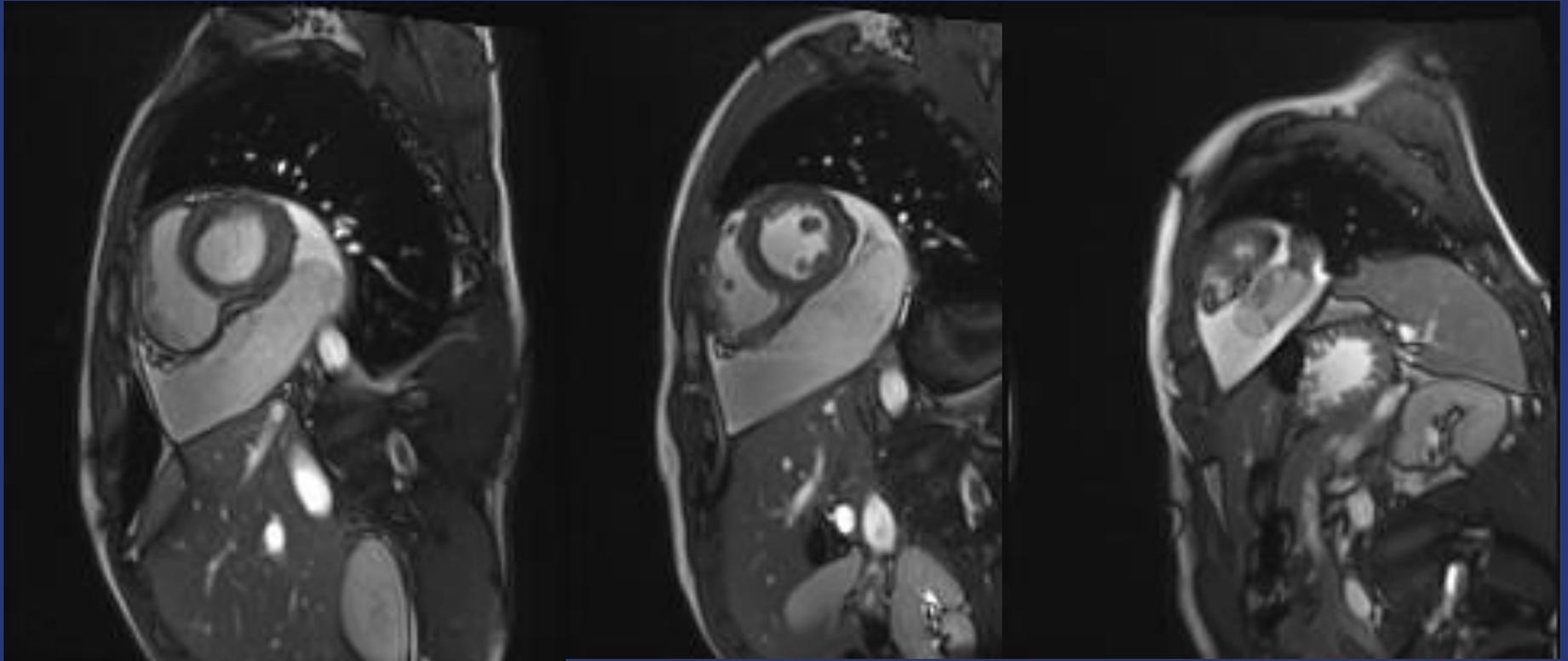

CMR



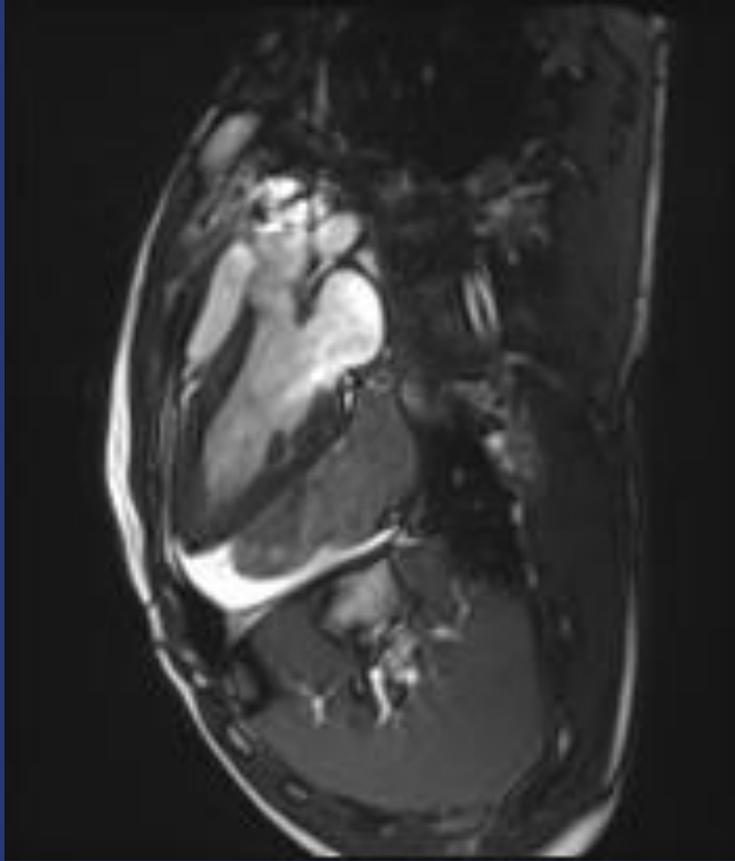

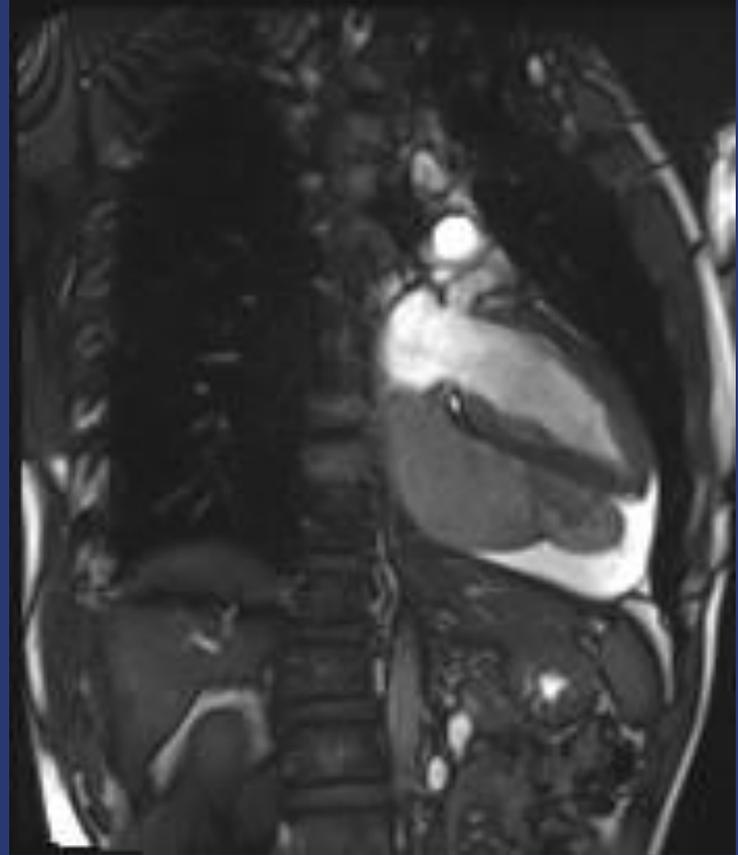

CMR

T1WI(脂肪抑制), 增强前

T1WI(脂肪抑制), 增强后

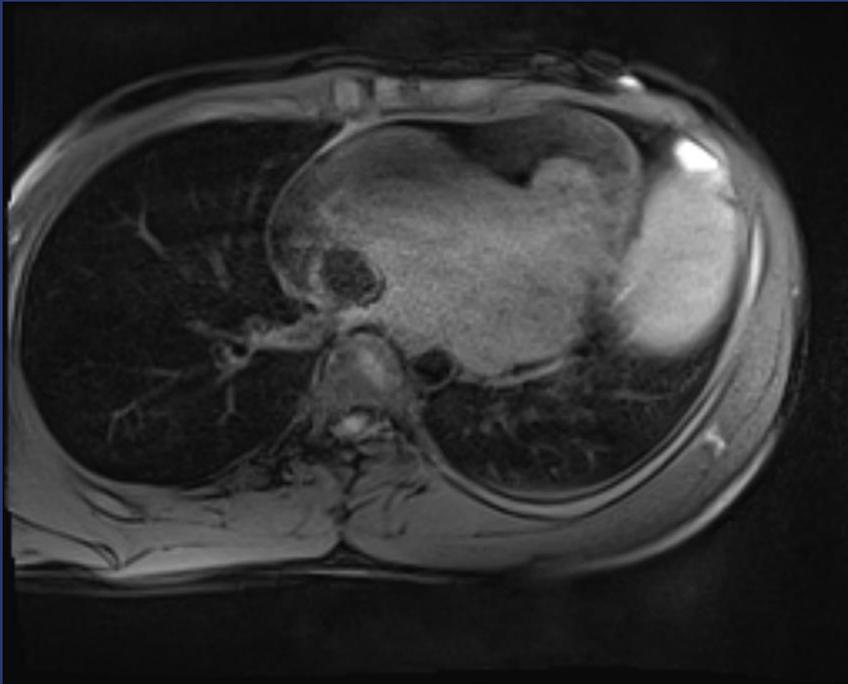

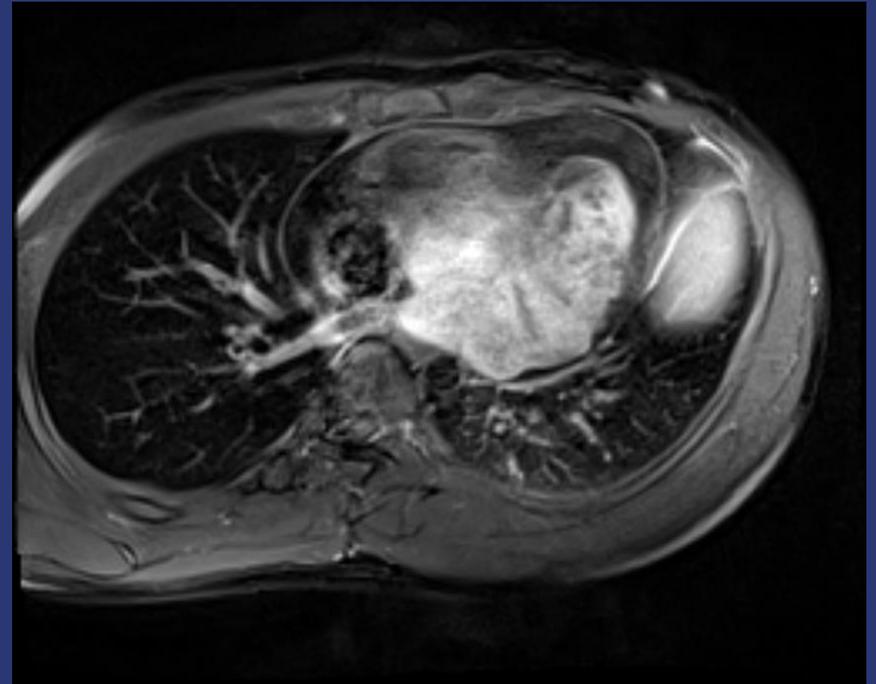

CMR

延迟增强



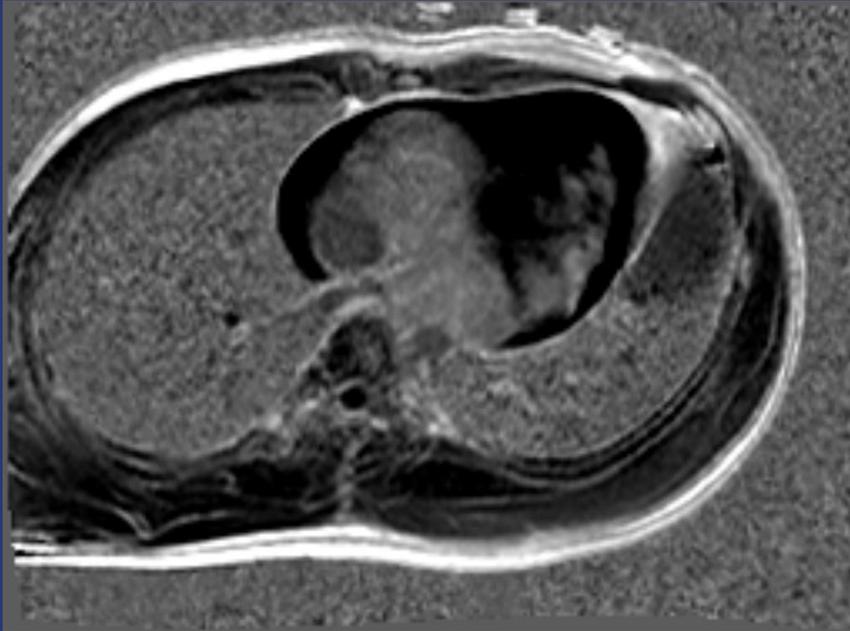

延迟增强



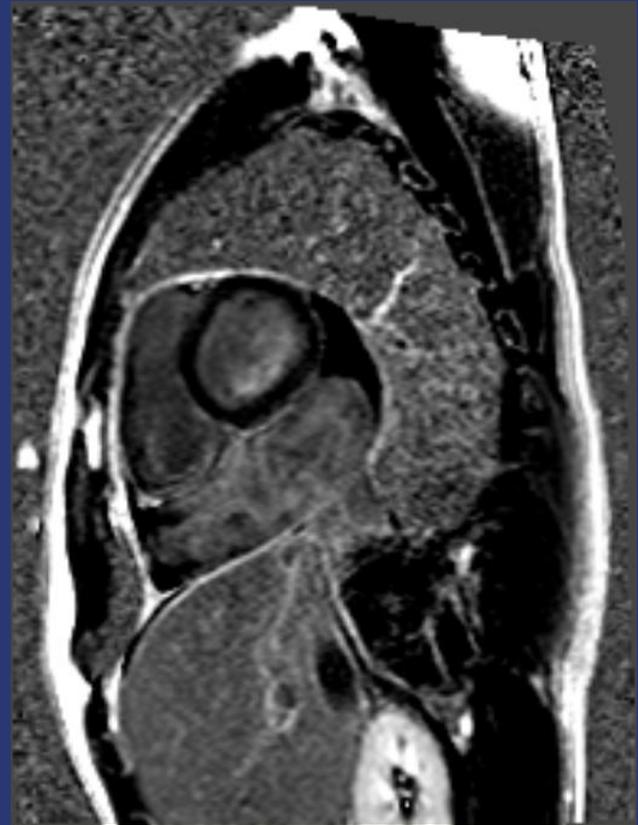

问题

- 该病例的诊断是……